



# Thyrotoxic Periodic Paralysis in a Caucasian Adolescent Male

Laaibah Ejaz, MBBS, Kimberly Rush, MD  
Department of Pediatrics, SUNY Upstate Medical University

## HISTORY

A 19-year-old Caucasian male presented with acute onset of bilateral lower extremity weakness. Symptoms began one day prior with difficulty moving his legs or standing after waking from sleep. He denied recent fevers, respiratory symptoms, numbness, paresthesia or myalgia.

## PHYSICAL EXAMINATION

On arrival he was found to be hypertensive and tachycardic. Physical examination revealed 1/5 strength in bilateral lower extremities but full strength in upper extremities. His sensation was intact throughout. The remainder of the exam was within normal limits.

## DIAGNOSTIC WORKUP

Hemoglobin	14.3	Sodium	139
Hematocrit	42.1	<b>Potassium</b>	<b>1.9</b>
WBC	7.2	<b>Bicarbonate</b>	<b>18</b>
Platelets	316	Chloride	108
		BUN	17
ESR 3		Creatinine	0.53
CRP < 3.0		Calcium	9.0
Lyme panel negative		Magnesium	1.8
Troponin: negative			
CK 247			

Chest X-ray: unremarkable



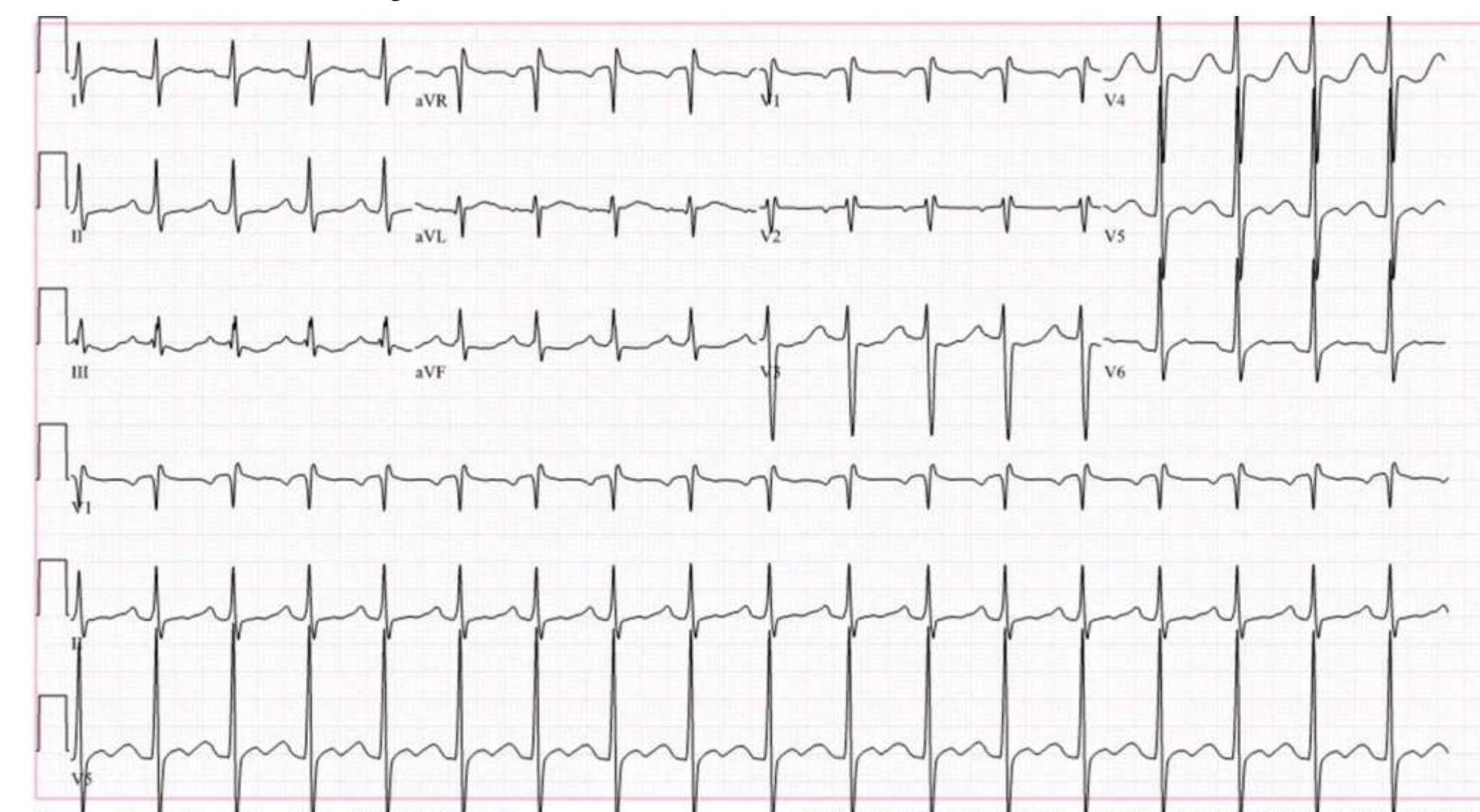

PICU Admission

TSH < 0.030 IU/ml, FT4 3.87 ng/dl

Thyroid ultrasound: Enlarged heterogeneous thyroid gland, no nodules

Thyroid-stimulating antibodies 14.40 IU/L

## FINAL DIAGNOSIS

- Thyrotoxic periodic paralysis due to Graves' Disease
- Metoprolol for acute thyrotoxicosis management
- Later switched to propranolol and started on daily methimazole prior to discharge
- Awaiting treatment for radioiodine ablation

## DISCUSSION

### Thyrotoxic periodic paralysis

- Hypokalemia, acute onset of lower extremity weakness, hyperthyroidism
- Mostly found in adult Asian males
- In the past two decades, less than 20 cases in adolescents reported
- Hyperthyroidism → increased tissue responsiveness to beta-adrenergic stimulation → increased sodium-potassium ATPase activity on the skeletal muscle membrane → intracellular potassium shift → hypokalemia, muscle weakness, potential cardiac arrhythmias
- Acute treatment: potassium replacement with cardiac monitoring, beta-blocker
- Definitive management: treating hyperthyroidism