

Dissection Unit 9:

Posterior Abdominal Wall

Hiatuses of the Diaphragm =

“I Ate Ten Eggs At Twelve”

- I Ate = IVC (Caval Hiatus) at T8
- Ten Eggs = Esophageal Hiatus at T10
- At Twelve = Aortic Hiatus at T12

The Abdominal Aorta (T12) and Branching Arteries:



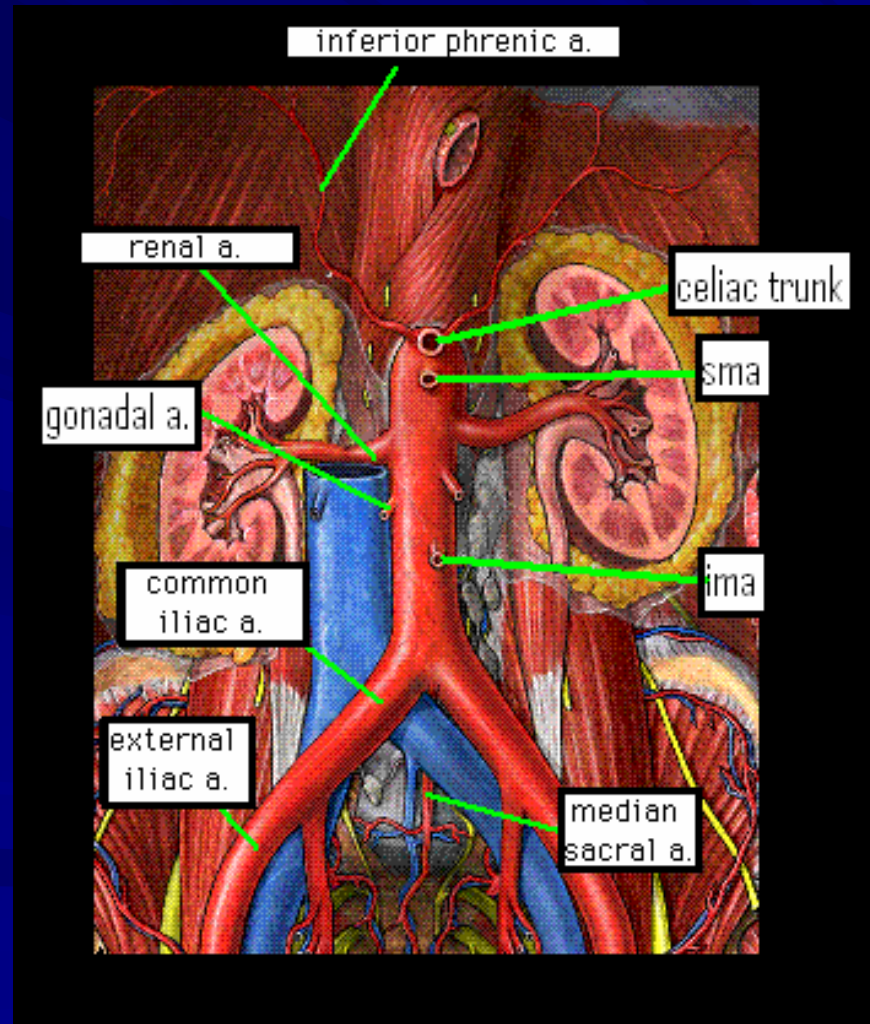

The Inferior Vena Cava (T8) and Contributing Veins:



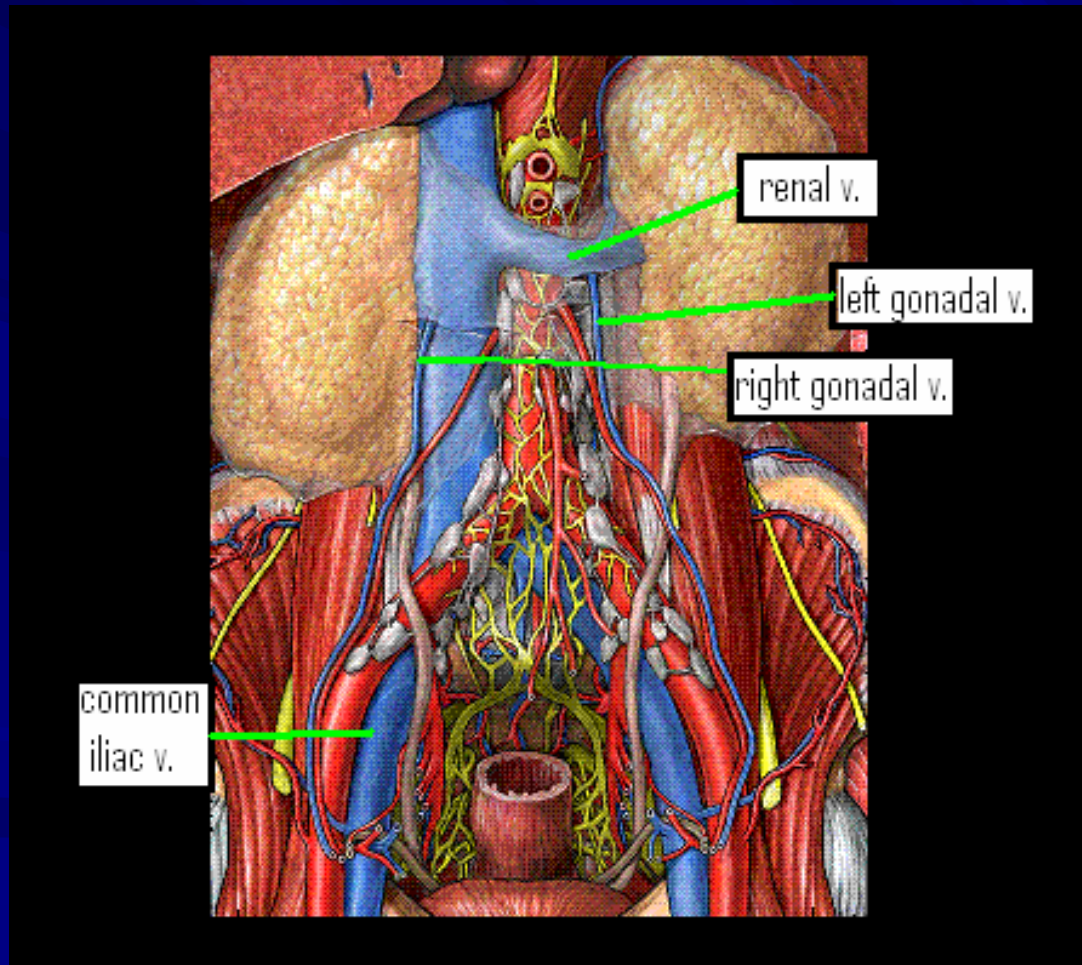

The Kidney (Bisected):



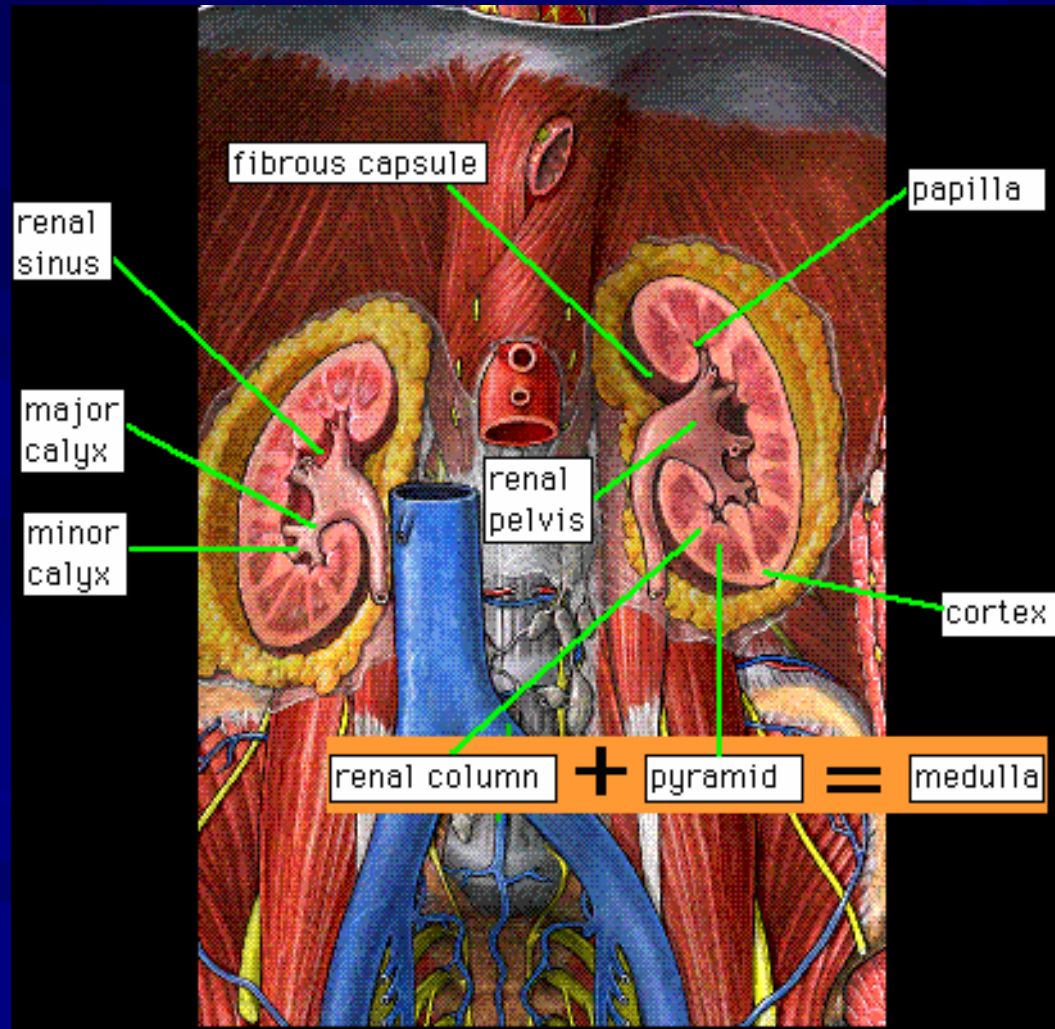

Posterior Abdominal Wall Musculature:



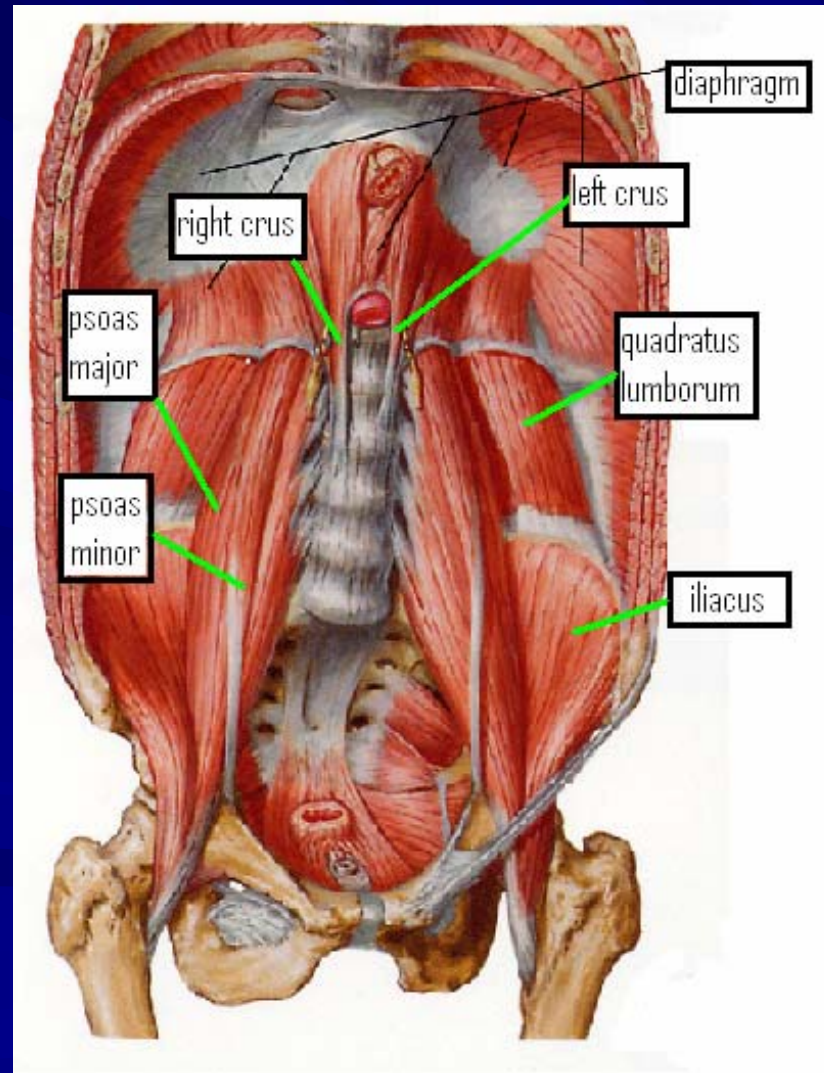

Posterior Abdominal Wall Nerves:



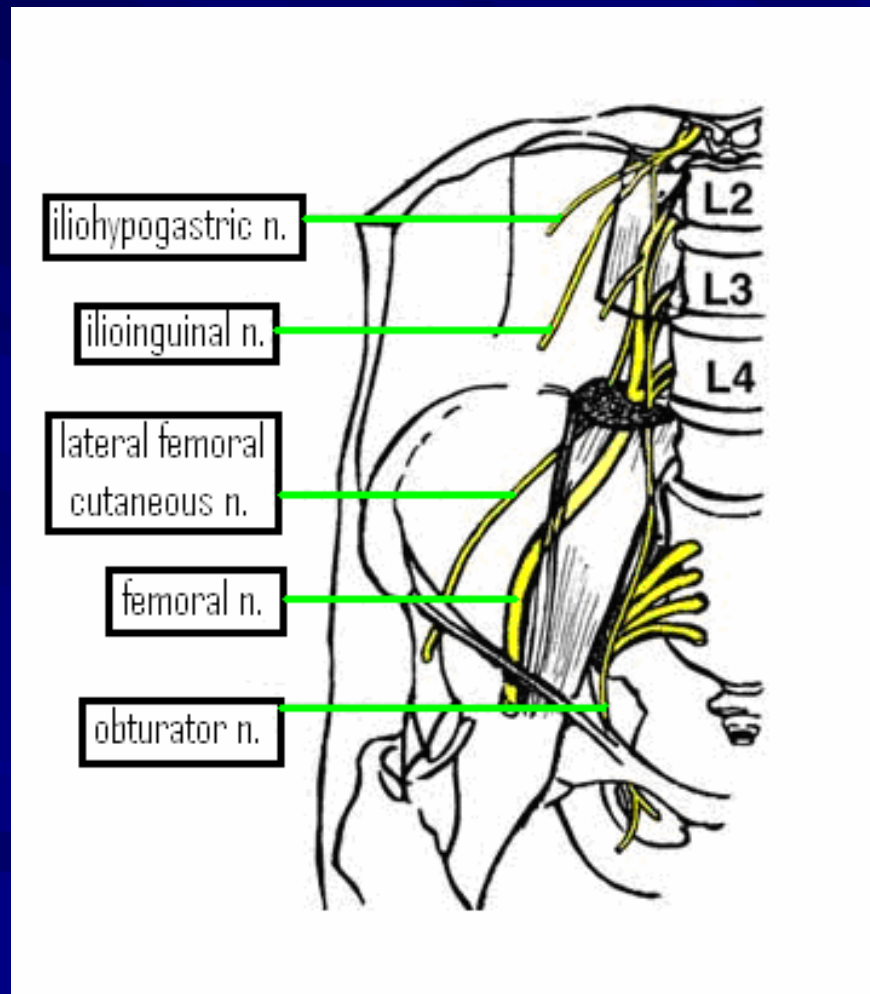

Anatomy Lab Simulator
Website:

http://kobiljak.msu.edu/CAI/ANT551/Unit03_mm.html